



CardioRisk Laboratories

At the Heart of Good Health

♥ DETECT
♥ ASSESS
♥ PREVENT

CARDIORISK AAA SCREENING

Patient Name: SIMONTON, AMANDA Date: 03-27-2025

DOB: 05/21/1997 Sex: F

Referring Provider: AMY BASS

Vascular Technician: TIFANY DOUGLAS

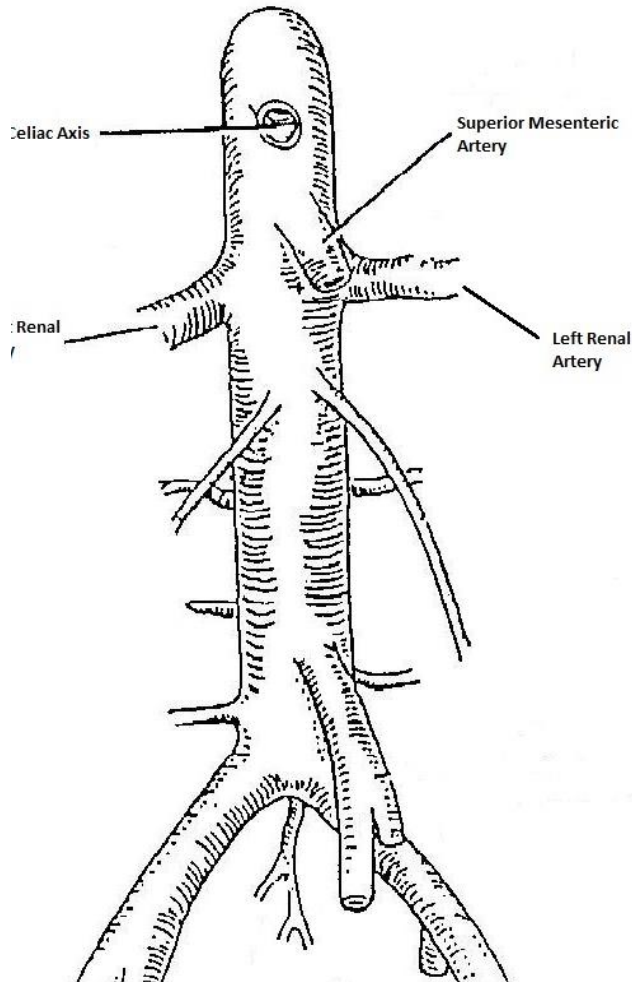

Aorta Prox

1.3 cm Trans X 1.1 cm AP

Aorta Mid

1.2 cm Trans X 1.2 cm AP

Aorta Distal

1.3 cm Trans X 1.3 cm AP

Comments: No Abdominal Aortic Dilatation / Aneurysm was identified in the submitted images. No plaque was identified in the submitted images.

Early Detection of Cardio-Vascular Disease..."before it's too late"



